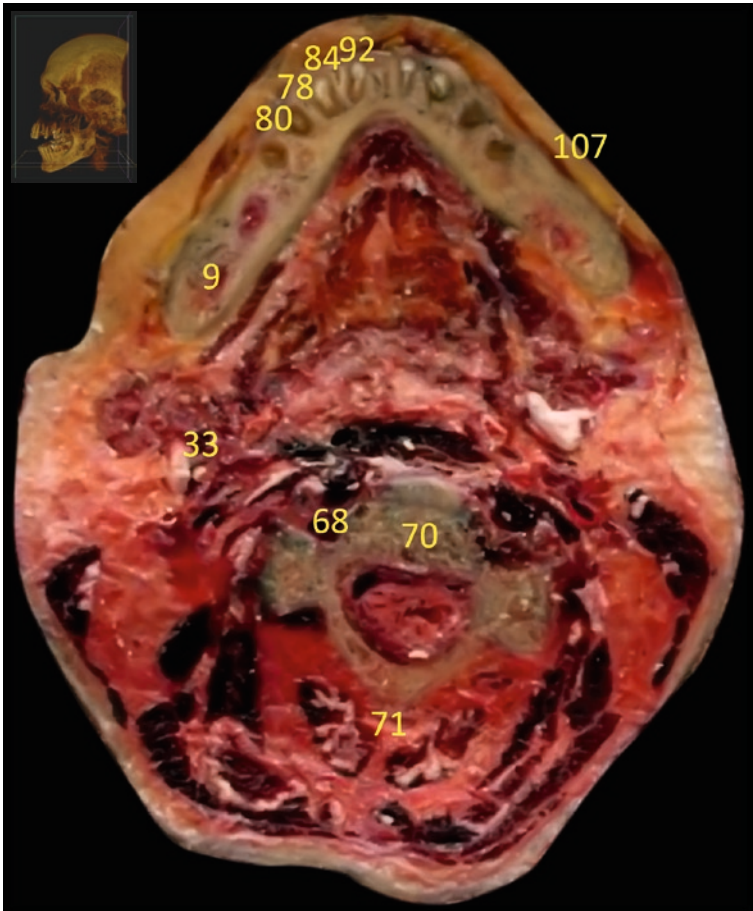
9 – Mandible-body
 33 – Temporal bone-styloid process
 68 – C2 Axis-transverse process
 70 – C2 Axis-body
 71 – C2 Axis-spine

78 – Mandibular cuspid (Root)
 80 – Mandibular first bi-cuspid (Root)
 84 – Mandibular lateral incisor teeth (Root)
 92 – Maxillary central incisor teeth (Root)
 107 – Face

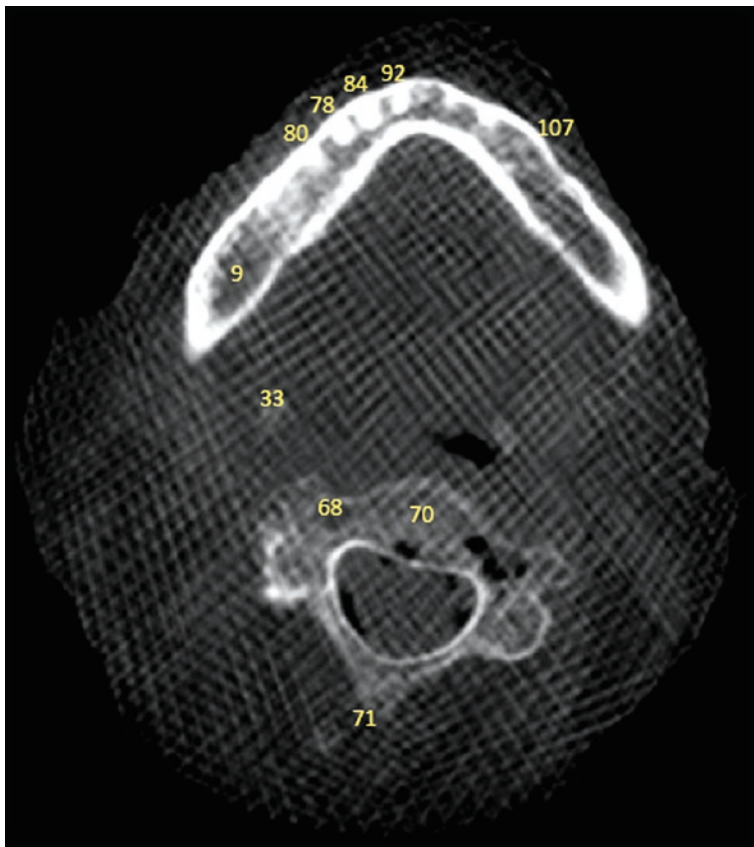

- | | |
|------------------------------------|--|
| 9 – Mandible-body | 78 – Mandibular cuspid (Root) |
| 33 – Temporal bone-styloid process | 80 – Mandibular first bi-cuspid (Root) |
| 68 – C2 Axis-transverse process | 84 – Mandibular lateral Incisor teeth (Root) |
| 70 – C2 Axis-body | 92 – Maxillary central incisor teeth (Root) |
| 71 – C2 Axis-spine | 107 – Face |

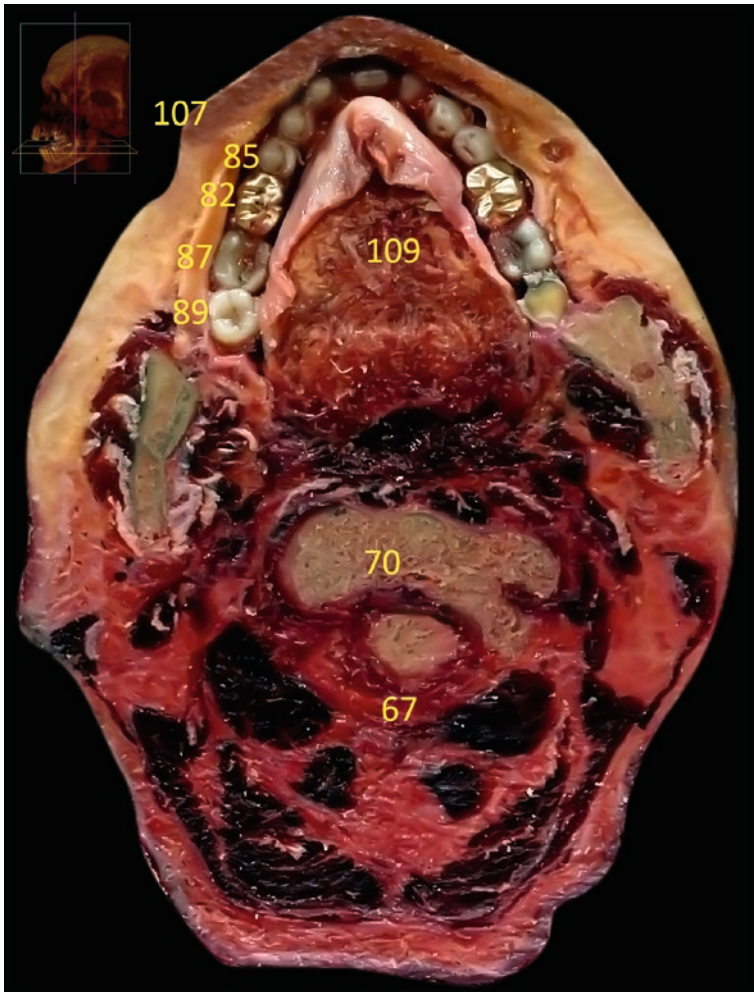

67 – C1 Atlas-posterior arch/ tubercle
 70 – C2 Axis-body
 82 – Mandibular first molar (Root)
 85 – Mandibular second bi-cuspid (Crown)

87 – Mandibular second molar (Crown)
 89 – Mandibular third molar (Crown)
 107 – Face
 109 – Tongue



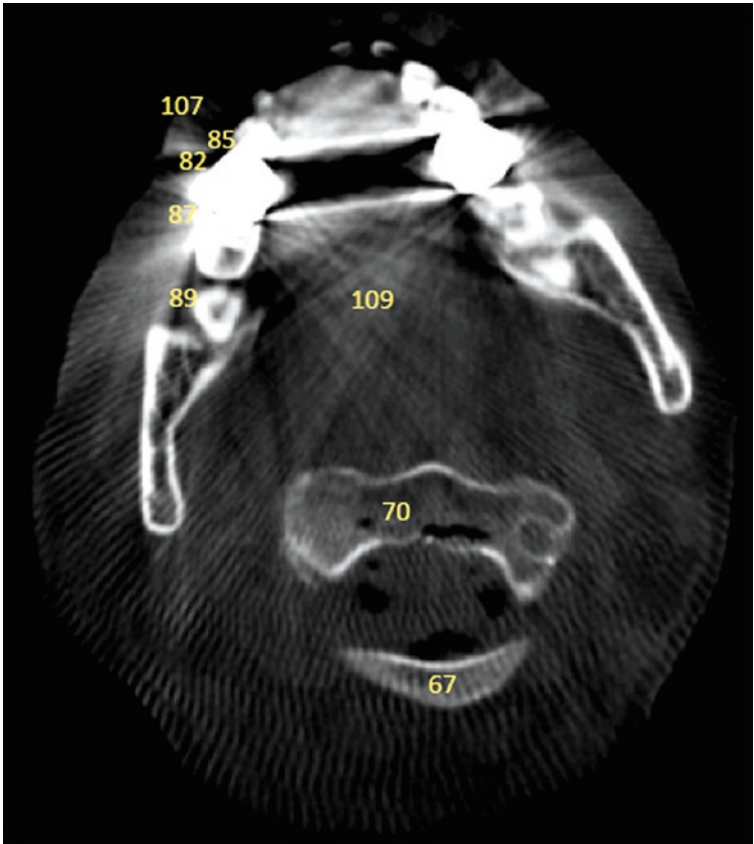

67 – C1 Atlas-posterior arch/ tubercle	87 – Mandibular second molar (Crown)
70 – C2 Axis-body	89 – Mandibular third molar (Crown)
82 – Mandibular first molar (Root)	107 – Face
85 – Mandibular second bi-cuspid (Crown)	109 – Tongue



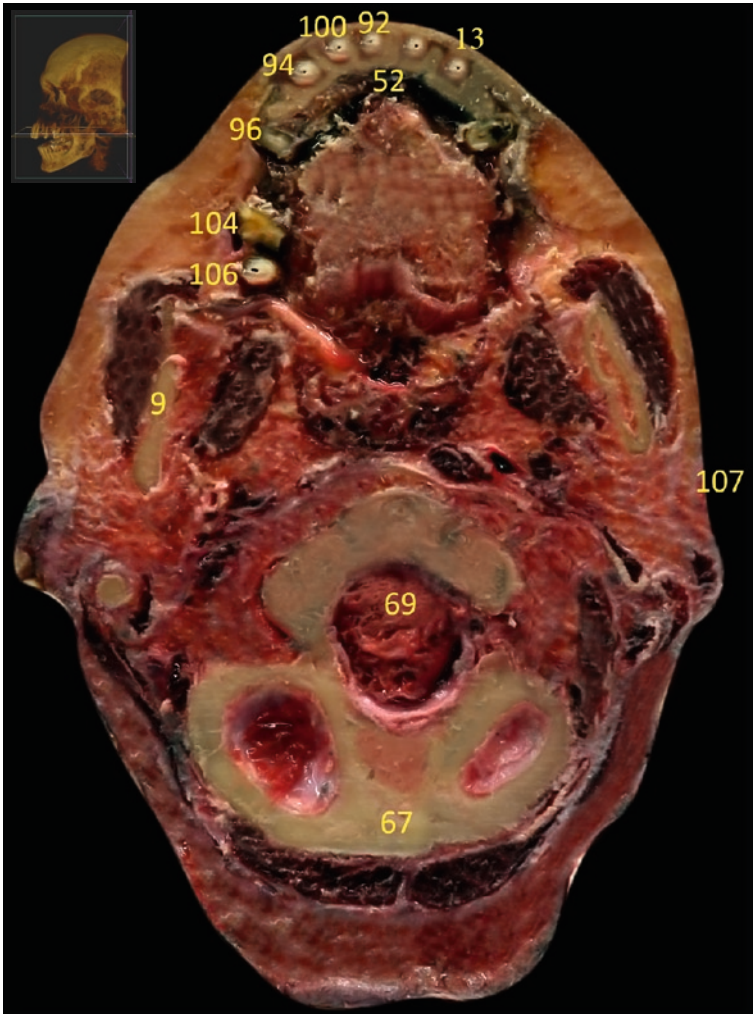

- | | |
|---|--|
| 9 – Mandible-body | 94 – Maxillary cuspid (Root) |
| 13 – Maxilla-alveolar bone | 96 – Maxillary first bi-cuspid (Root) |
| 52 – Incisive canal | 100 – Maxillary lateral incisor teeth (Root) |
| 65 – C1 Atlas-body | 104 – Maxillary second molar (Root) |
| 67 – C1 Atlas-posterior arch/tubercle | 106 – Maxillary third molar (Root) |
| 69 – C2 Axis-dens | 107 – Face |
| 92 – Maxillary central incisor teeth (Root) | |



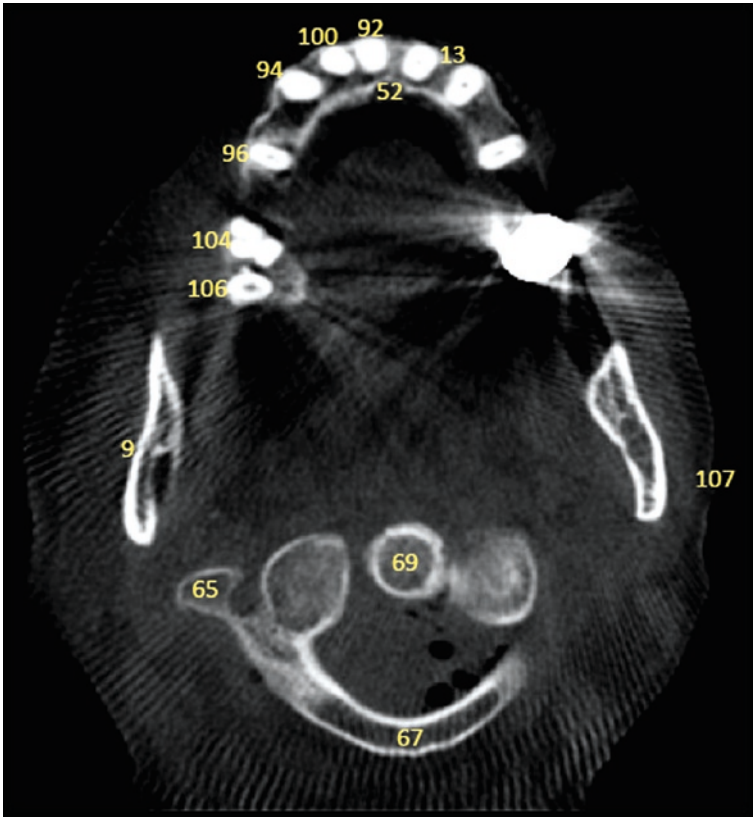

- | | |
|---|--|
| 9 – Mandible-body | 94 – Maxillary cuspid (Root) |
| 13 – Maxilla-alveolar bone | 96 – Maxillary first bi-cuspid (Root) |
| 52 – Incisive canal | 100 – Maxillary lateral incisor teeth (Root) |
| 65 – C1 Atlas-body | 104 – Maxillary second molar (Root) |
| 67 – C1 Atlas-posterior arch/tubercle | 106 – Maxillary third molar (Root) |
| 69 – C2 Axis-dens | 107 – Face |
| 92 – Maxillary central incisor teeth (Root) | |



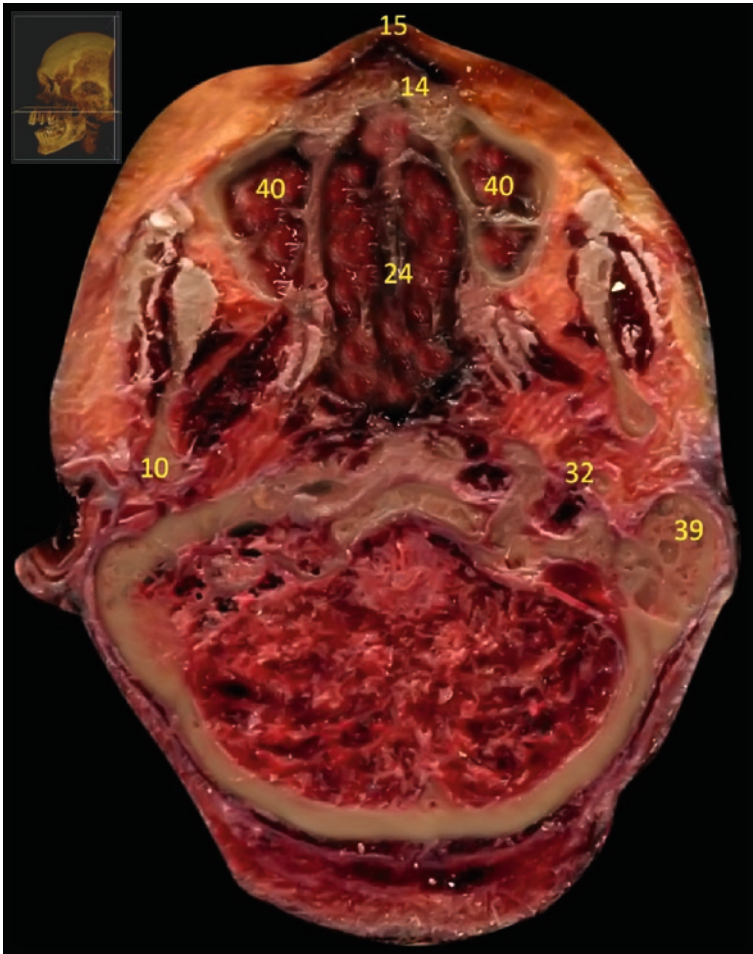

10 – Mandible-condyle

14 – Maxilla-anterior

15 – Maxilla-anterior nasal spine

24 – Palatine bone-vomer

32 – Temporal bone

39 – Mastoid air cells

40 – Maxillary sinus



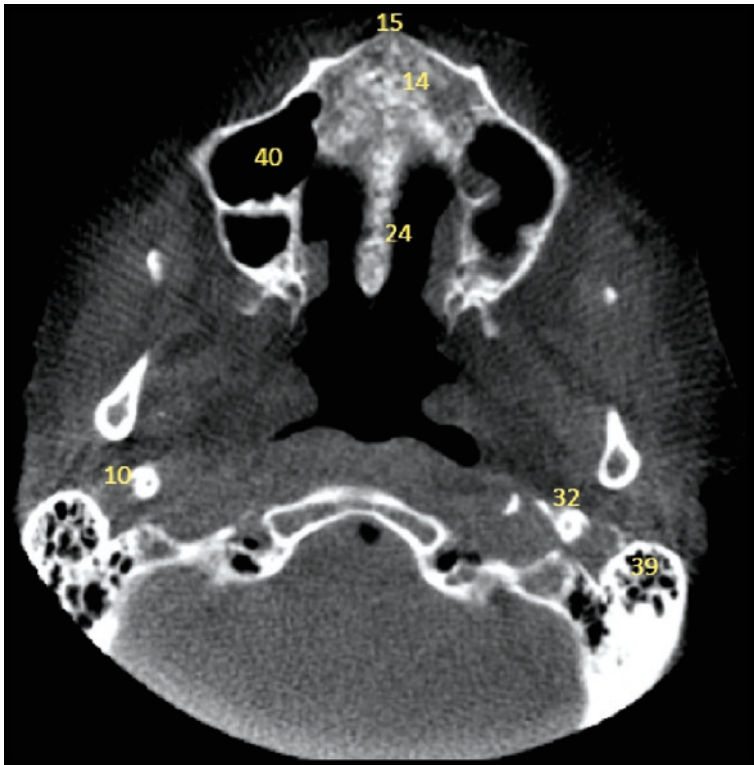

10 – Mandible-condyle

14 – Maxilla-anterior

15 – Maxilla-anterior nasal spine

24 – Palatine bone-*vomer*

32 – Temporal bone

39 – Mastoid air cells

40 – Maxillary sinus



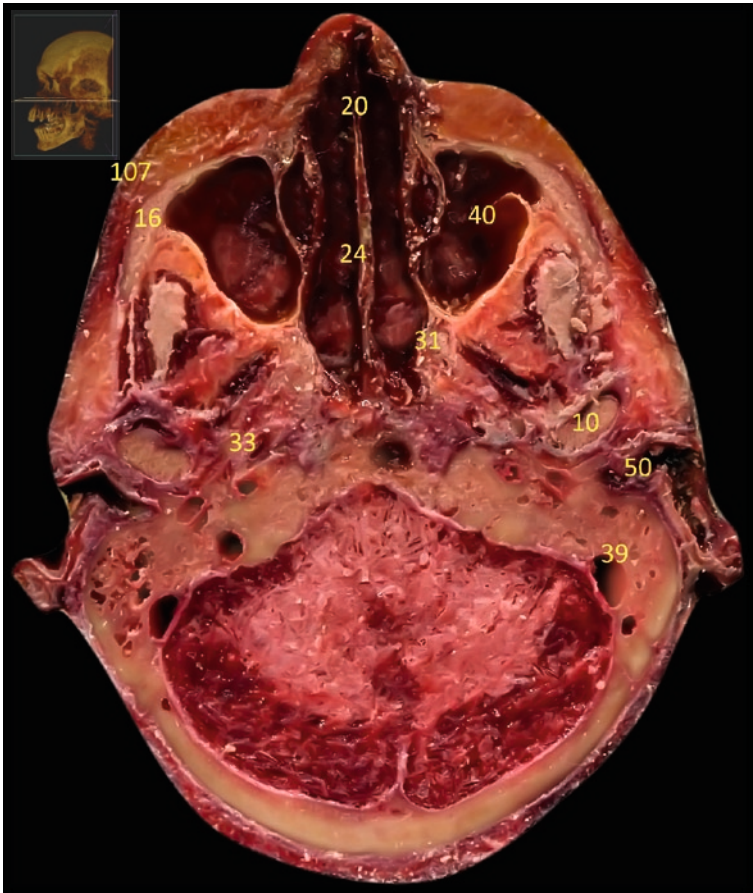

- | | |
|--------------------------------|------------------------------------|
| 10 – Mandible-condyle | 33 – Temporal bone-styloid process |
| 16 – Maxilla-zygomatic process | 39 – Mastoid air cells |
| 20 – Nasal septum | 40 – Maxillary sinus |
| 24 – Palatine bone-vomer | 50 – Auricular canal |
| 31 – Sphenoid bone | 107 – Face |

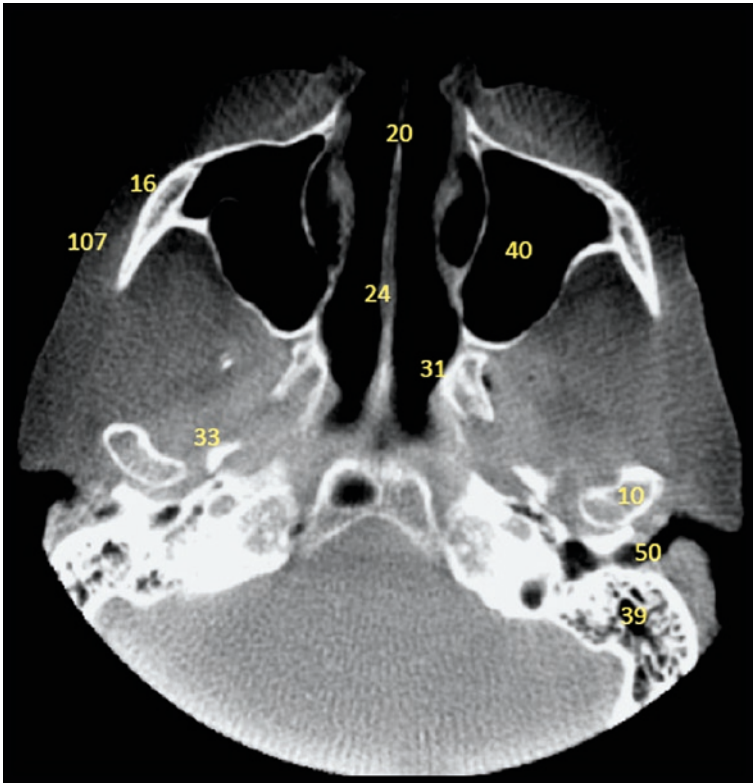

- | | |
|-----------------------------------|------------------------------------|
| 10 – Mandible-condyle | 33 – Temporal bone-styloid process |
| 16 – Maxilla-zygomatic process | 39 – Mastoid air cells |
| 20 – Nasal septum | 40 – Maxillary sinus |
| 24 – Palatine bone – <i>vomer</i> | 50 – Auricular canal |
| 31 – Sphenoid bone | 107 – Face |



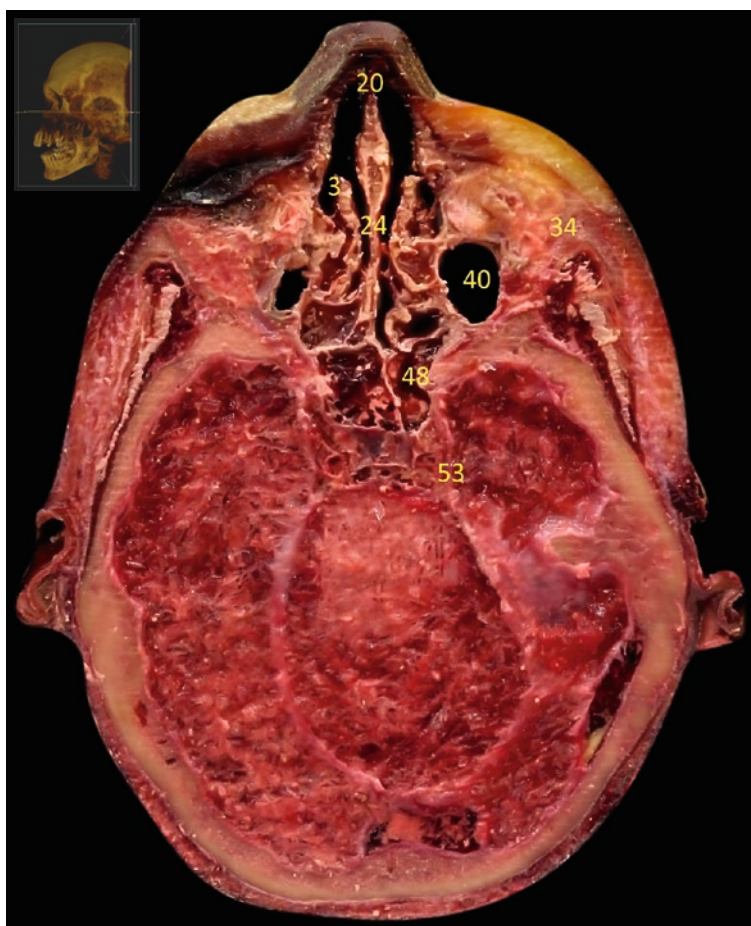

3 – Concha-superior
20 – Nasal septum
24 – Palatine bone-vomer
34 – Zygoma

40 – Maxillary sinus
48 – Sphenoid sinus
53 – Internal carotid artery



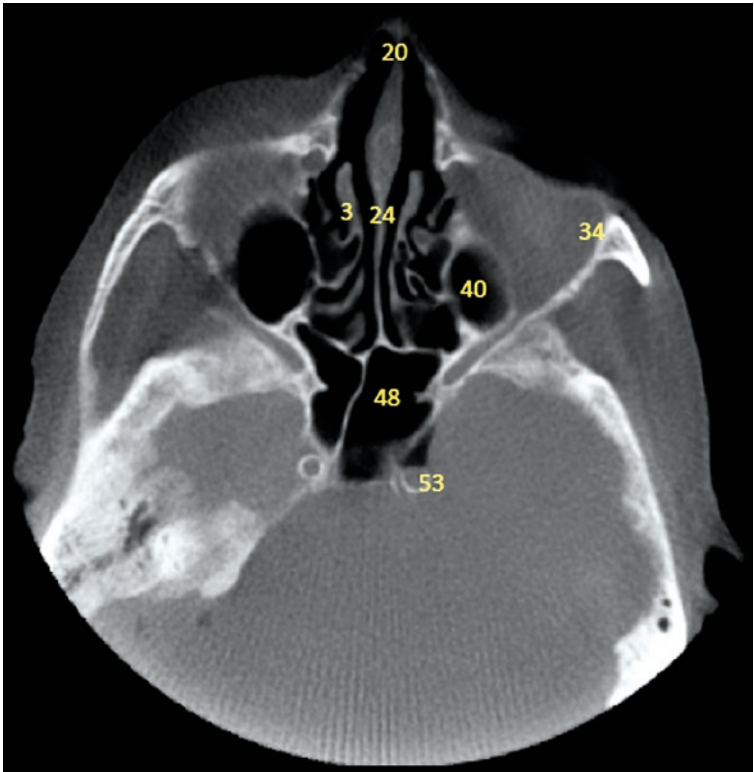

3 – Concha-superior
20 – Nasal septum
24 – Palatine bone-*vomer*
34 – Zygoma

40 – Maxillary sinus
48 – Sphenoid sinus
53 – Internal carotid artery



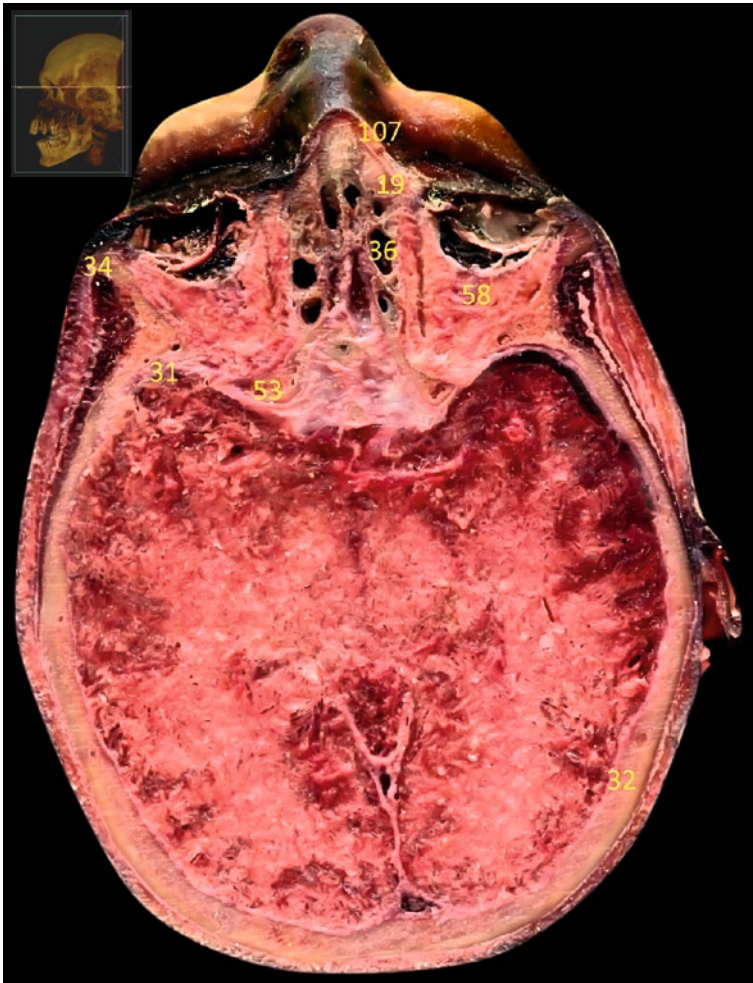

19 – Nasal bone
31 – Sphenoid bone
32 – Temporal bone
34 – Zygoma

36 – Ethmoid sinus
53 – Internal carotid artery
58 – Orbit
107 – Face



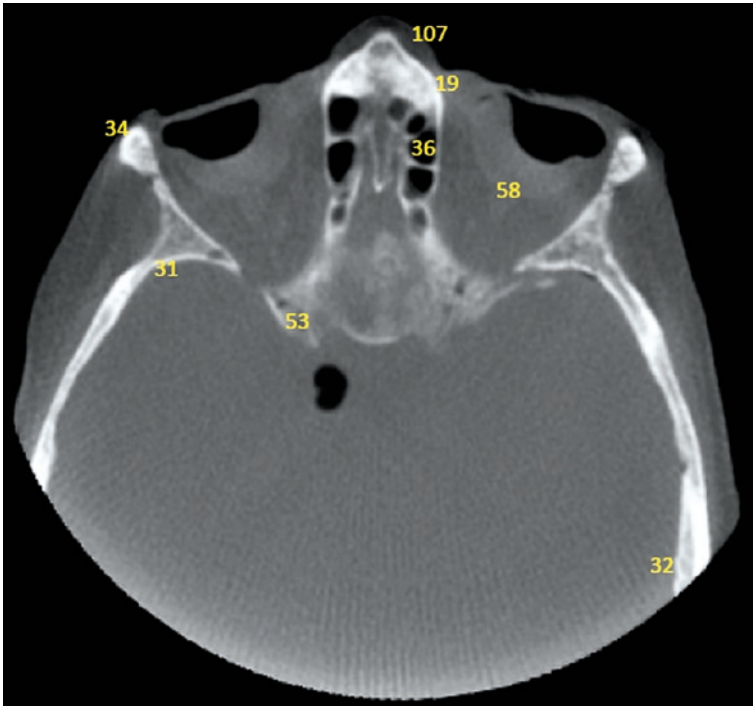

19 – Nasal bone
31 – Sphenoid bone
32 – Temporal bone
34 – Zygoma

36 – Ethmoid sinus
53 – Internal carotid artery
58 – Orbit
107 – Face



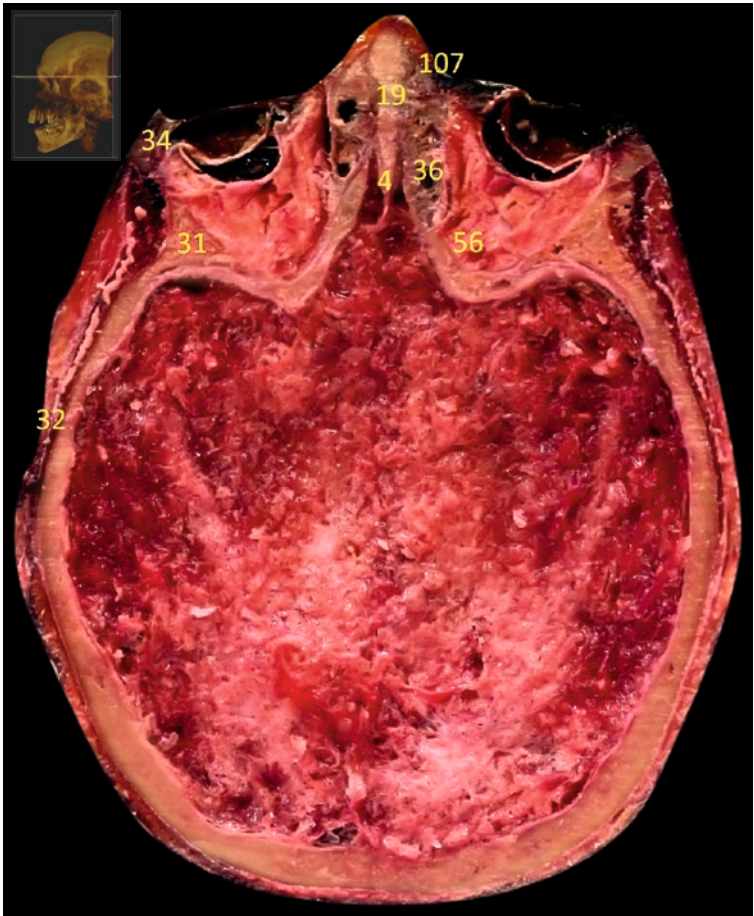

4 – Ethmoid bone-*crista galli*
19 – Nasal bone
31 – Sphenoid bone
32 – Temporal bone

34 – Zygoma
36 – Ethmoid sinus
56 – Optic nerve canals
107 – Face



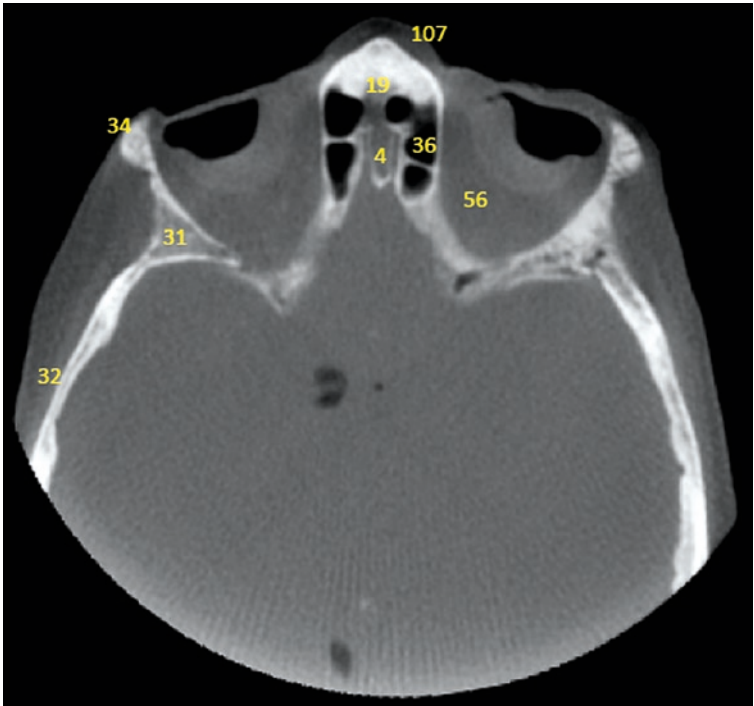

4 – Ethmoid bone-*Crista galli*
19 – Nasal bone
31 – Sphenoid bone
32 – Temporal bone

34 – Zygoma
36 – Ethmoid sinus
56 – Optic nerve canals
107 – Face



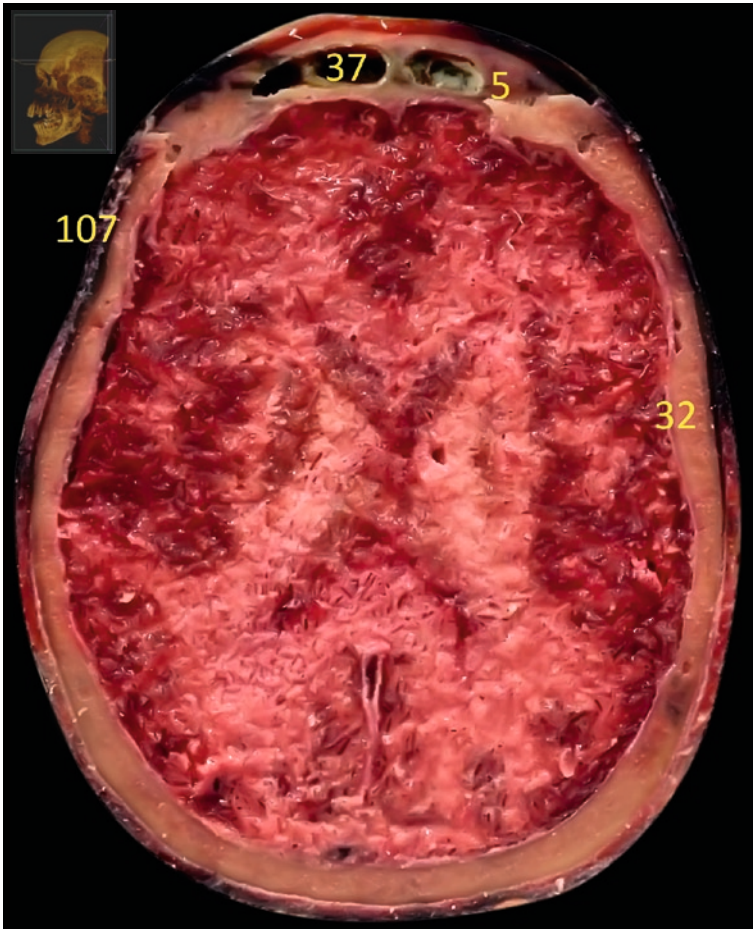

5 – Frontal bone
32 – Temporal bone

37 – Frontal sinus
107 – Face



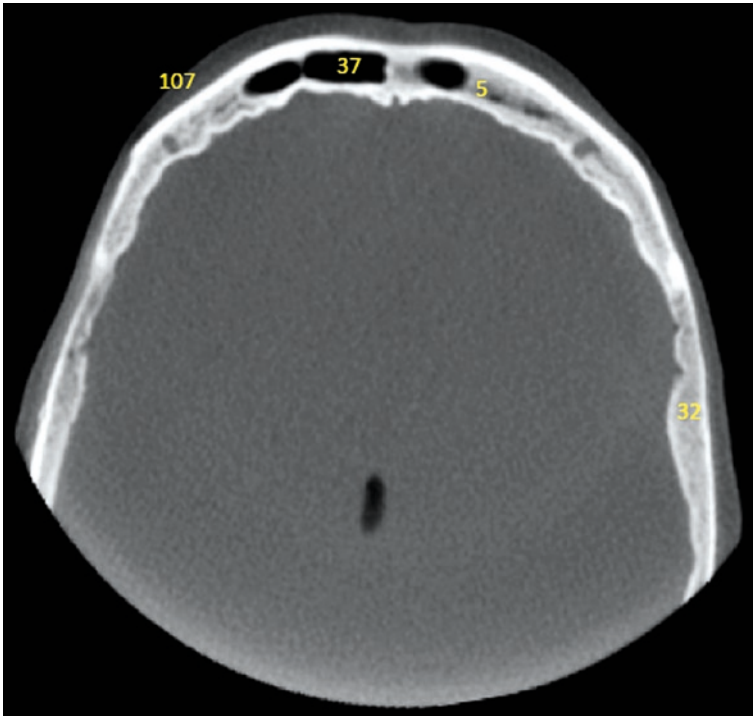

5 – Frontal bone
32 – Temporal bone

37 – Frontal sinus
107 – Face

Cone Beam CT of the Head and Neck

An Anatomical Atlas

Kau, C.H.; Abramovitch, K.; Kamel, S.G.; Bozic, M.

2011, IX, 66 p. 46 illus. in color., Softcover

ISBN: 978-3-642-12703-8